# Efficacy and Safety of a Low Cost Glaucoma Drainage Device Implantationin Refractory Glaucoma - A Prospective Longitudinal Study.

Habiba Sultana<sup>1</sup>, BipulKumer De Sarker<sup>2</sup>,Syed Jahangir kabir<sup>2</sup>, Tania Rahman Chhara<sup>2</sup>,Anisur Rahman<sup>2</sup>, Salma Manjur<sup>2</sup>, Md Iftekher Iqbal<sup>2</sup>, SamiaMazumder Koli<sup>1</sup>, Akhter Ferdoshe Jahan<sup>1</sup>.

<sup>1</sup>Long term fellow, Glaucoma, Ispahani Islamia Eye Institute & Hospital, Bangladesh.

<sup>2</sup>Consultant Glaucoma, Ispahani Islamia Eye Institute & Hospital, Bangladesh

Submitted: 01-07-2022 Revised: 04-07-2022 Accepted: 08-07-2022

#### **ABSTRACT:**

#### **Purpose:**

To determine the efficacy and safety of a low cost glaucoma drainage device implantation in refractory glaucoma.

#### **Materials and Methods:**

In this prospective, longitudinal study 30 Patients of refractory glaucoma where we implanted low cost glaucoma drainage device- Aurolab Aqueous Drainage Implant (AADI) werestudied between November 2021 to April 2022. All surgeries was performed by a single surgeon using the same technique eachtime. The patients were followed up for 3 months postoperatively. Outcome measures were postoperative intraocular pressure(IOP), Best corrected visual acuity (BCVA), number of antiglaucoma medications and complication after surgery .Complete success was defined as an IOP ≥5 and ≤21 mm Hg, with no additional glaucoma medications.

#### **Results:**

The majority of the patients were male (56.7%), where female were 43.3%. The mean age was  $24.97~(\pm 16.5)$ . There was significant decrease in mean preoperative IOP from  $31.67~(\pm 9.8)$  mmHg to  $12.7~(\pm 4.0)$  mmHg at 3 months follow up with mean percentage of reduction of 59.9% (P value <0.001). Mean number of preoperative topical antiglaucoma medications (AGM) decreased from  $3.17~(\pm 0.59)$  to  $0.17~(\pm 0.53)$  at 3 months follow up. Visual acuity remains stable in 10~(33.3%) eyes, improved in 9~(30%) eyes and deteriorated in 11

(36.7%) eyes. Complications occurred in 4 patients (13.3%), where hyphaema in 1 (3.3%) patient, choroidal detachment (CD) in 1 (3.3%) patient and choroidal detachment with retinal detachment in 2(6.6%) patients. The overall success rate was (96.6%).

## **Conclusions:**

Non valved low cost glaucoma drainage device (AADI) is effective and safe for patients with refractory glaucoma with good intraocular pressure control. Still further follow-up is recommended to see sustainability over time.

**Keywords:** Non valved Glaucoma Drainage Device,GDD,refractory glaucoma, Aurolab Aqueous Drainage implant,AADI.

# I. INTRODUCTION:

Refractory glaucomas are challenging to treat as medical therapy is usually ineffective; additionally, these either do not respond well to conventional filtering surgery or have high failure rates<sup>1</sup>

Aqueous drainage implants have become the mainstay in the management of eyes with refractory glaucoma, which typically involve eyes with prior failed trabeculectomy or secondary glaucomas that are known to be high risk for failure of trabeculectomy, such as neovascular or uveitic glaucoma. Greater severity of glaucoma usually leads to more medications and escalating costs of treatment.

# International Journal of Advances in Engineering and Management (IJAEM)

Volume 4, Issue 7 July 2022, pp: 254-263 www.ijaem.net ISSN: 2395-5252

Typically, GDDs create alternate pathways by channeling aqueous from the anterior chamber to an equatorial plate through a long tube and promote bleb formation posteriorly.<sup>4</sup>

The most commonly used drainage devices are the Baerveldt glaucoma implant which is without a valve mechanism and the Ahmed glaucoma implant, which has an intrinsic valve mechanism to prevent overfiltration and thus prevent hypotony<sup>5</sup>. Two randomized control trials evaluated the safety and efficacy of the Baerveldt versus Ahmed valve for treating eyes with refractory glaucoma and found the Baerveldt to have lower failure rates at 5 years, but it carried a slightly higher risk of hypotony<sup>5-7</sup>.Despite the proven efficacy of these devices in managing complicated eyes with intractable glaucoma the cost burden prohibits their widespread application, especially in the developing world where patients socio-economic status is an important determinant for choosing treatment options.

Most devices are imported from the West, expensive, and unaffordable to a large majority of patients with refractory glaucoma. Thus, there is a need for newer and more affordable drainage implants to address the situation and meet the increasing demand of drainage implants.

The Aurolab Aqueous Drainage Implant (AADI; Aurolab, Madurai, India) is a new, low-cost drainage implant based on similar principles as the Baerveldt implant, is without a valve, and has been shown to be effective in lowering IOP in some recent studies <sup>8-11</sup>.

Professor George Baerveldtauthorised the use of his very successful design, and the device was manufactured in collaboration with the Bascom Palmer Eye Institute, Miami, Florida. The AADI was made commercially available in India in June 2013. <sup>12</sup>

The 32-mm long end plate extends beyond 2 clock hours of circumference on the equatorial sclera. Though the implant is available for use in India, there are only a couple of published data about the safety or efficacy of this implant; 13,14

There is evidence that non-valved implants fare better, with lower target IOP achievable with lesser number of anti-glaucoma medications and a lower failure rate. <sup>15</sup>

# II. METHODS

This prospective longitudinal study included 30 patients of refractory glaucoma who underwent AADI surgery from November 2021 to April 2022 with 3 months postoperative follow up.Informedconsent was obtained from all eligible

participants before undertaking surgery. The institutional review board of IspahaniIslamia Eye Institute and Hospital provided ethical approval for this study. Inclusion criteria was eyes with uncontrolled IOP refractory to medical treatment and conventional filtering surgery and eyes considered at high risk of failure following conventional filtrering surgery .Exclusion criteria was eyes where Goldmannapplanation tonometry is hazardous likekeratoprosthesis, uncontrolled systemic disease active ocular disease and poor compliance or unable to give follow up.Patient demographics such as age ,gender, residence, were noted followed by comprehensive ophthalmological examination including recording baseline corrected best visual of preoperative glaucoma acuity(BCVA),IOP, parameters ,etiology of glaucoma, previous history of failed filtering surgery and visual field assessment, number of antiglaucoma medications(AGM) and complication after surgery. Main outcome variable was post operative intra ocular pressure. The secondary outcome measures were number of AGMs, BCVA, and complications. Complete success was defined as IOP  $\geq 5$  and  $\leq 21$ mm Hg without use of AGM. Qualified success was defined as fulfilling the above IOP criteria with the use of AGM. Total success included complete and qualified success. Failure was defined as the inability to fulfill IOP criteria, loss of perception of light, explantation of device, or any additional glaucoma surgery (second glaucoma drainage device, transscleral diode endoscopic diode laser) to reduce IOP.

#### Surgical procedure

All surgeries was performed by a single surgeon. .The quadrant of choice for the implant was the superotemporal quadrant, followed by the inferior temporal, inferior nasal quadrants or superonasal quadrant, depending on the condition of the conjunctiva in that region. A 3-hour to 5hour conjunctival peritomy was performed. Blunt dissection was used to lyse adhesions of conjunctiva and Tenon's capsule from the sclera in the selected quadrant. The superior and lateral recti muscles (for superotemporal implantation) or inferior and medial recti muscles (for inferonasal implantation) were sequentially isolated, and 1 wing of the AADI was placed beneath adjacent muscle bellies. Patency of tube is checked and tube is ligated with 6-0 vicryl .The explant was then secured to the sclera 9 to 10 mm posterior to the limbus using 2 interrupted sutures of 9-0 nylon (Aurolab) through the fixation holes. The suture knots were rotated into the fixation holes to prevent



conjunctiva. compressing 9-0 nylon suture in the form of a box mattress was used to stabilize the tube to the sclera.. The suture knots are rotated into the fixation eyelets to prevent erosion through the conjunctiva. The tube length is shortened to approximately 13 mm (measuring 3 mm when placed across the limbus), with a beveled tip opening toward the cornea. A 23-gauge needle is used to create a track 1.5-2 mm behind the limbus through which the tube is inserted either into the anterior chamber just anterior and parallel to the iris for anterior chamber placement or behind the iris for a sulcus placement. It is covered with a partial thickness scleral patch graft.Conjunctiva and Tenon's capsule were reapproximated to the limbus and closed with 8-0 vicryl. At the conclusion of the procedure, a subconjunctival injection of steroid (Dexamethasone 2mg) is given.

Postoperative antibiotics was prescribed six times daily for 4 week, and topical

corticosteroids are prescribed six to eight times daily for 6–8 weeks and tapered. Topical cycloplegic eye drops were used as per requirement for 1-2 weeks. Antiglaucoma medications were continued as required for the postoperative IOP status. Follow-up visits scheduled at 1 day, 7 days, 1 month, 3 months postoperatively. Data was collected for the different outcome measures listed above which was analyzed using SPSS version 22 togenerate summary statistics (mean, median, range); percentages and proportions for the outcome measures listed above.

#### III. RESULTS

A total of 30 patients of refractory glaucoma were included in the study. The demographic and clinical data are summerized in tables below. The mean age was  $24.97(\pm 16.5)$  years, with male were 13(43.3%) and female were 17(56.7%).

Table 1: Distribution of Age group of the respondents

Age group of the Respondents	Frequency (n)	Percent (%)	Statistics
1 -16 Years	11	36.7	
17 - 40 Years	14	46.7	Mean= 24.97 (±16.5),
41 - 60 Years	4	13.3	Minimum= 5,  Maximum= 63,  Range= 58
Above 60 Years	1	3.3	italige 50
Total	30	100.0	

**Table 2: Distribution of Sex of the respondents** 

Sex	Frequency (n)	Percent (%)	
Female	13	43.3	
Male	17	56.7	
Total	30	100.0	



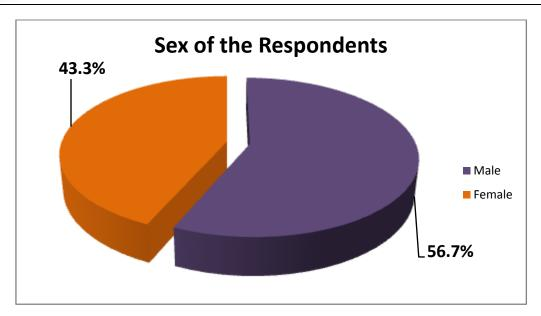

About 23.3% patients are illiterate, most of the patients (33.3%) complete their primary level,3.3% patients complete their graduation and 10% patients complete their post graduation.

**Table 3: Level of Education of the respondents** 

Tuble 5. Level of Education of the respondents			
Level of Education	Frequency (n)	Percent (%)	
Illiterate	7	23.3	
Primary	10	33.3	
Secondary	6	20.0	
Higher Secondary	3	10.0	
Post-graduation	3	10.0	
Graduation	1	3.3	
Total	30	100.0	

Most of the patients around 36.7% were student, only 6.7% patients service holder, 26.7% housewife, 16.7% day labour and 13.3% patients were businessman.

**Table 4: Occupational status of the respondents** 

Occupation	Frequency (n)	Percent (%)
Business	4	13.3
Day labor	5	16.7
Housewife	8	26.7
Service	2	6.7
Student	11	36.7
Total	30	100.0

Most of the patients(76.7%) came from rural area and only 23.3% patients came from urban.

# International Journal of Advances in Engineering and Management (IJAEM)

Volume 4, Issue 7 July 2022, pp: 254-263 www.ijaem.net ISSN: 2395-5252

**Table 5: Location of the respondents** 

Location of Address	Frequency (n)	Percent (%)	
Rural	23	76.7	
Urban	7	23.3	
Total	30	100.0	

Table6: Etiology of glaucoma

Tableo . Ethology of glaucoma			
	<b>2</b> • · · ·	Percentage (%)	
Absolute glaucoma + post DLCP	1	3.3	
Posttrab + IOID		6.7	
Congenital glaucoma + post trab	1	3.3	
Post trauma + RD surgery	1	3.3	
ICE syndrome +post trab	1	3.3	
ICE syndrome	4	13.3	
PACG + NVG	1	3.3	
Lasered PDR + NVG	2	6.7	
POAG +post trab+pseudophakia		3.3	
Pseudophakia + secondary glaucoma	3	10	
Pseudophakia + post RD surgery	1	3.3	
ROP + Post PPV	1	3.3	
Post PPV+ ciliary staphyloma	1	3.3	
Post repair corneal injury + RD+aphakia	1	3.3	
Post SFIOL	2	6.7	
Sturge weber syndrome	3	10	
Viral uveitis		3.3	
VKH +post trab with pseudophakia	1	3.3	
POAG+ Post Trab with ologen	1	3.3	
Post PPV with trab	1	3.3	

DLCP, Diode Laser Cyclophotocoagulation;IOID,Idiopathic orbital inflammatory disease;ICE ,Iridocorneal endothelial syndrome;PDR,Proliferativediabetec retinopathy , PACG-Primary angle closure glaucoma.POAG,Primary open angle glaucoma;NVG,Neovascularglaucoma;RD,Retinal detachment;PPV,Parsplanavitrectomy;SFIOL,Scler

al fixation intraocular lens;IOID,Idiopathic orbital inflammatory disease;VKH,VogtKoyanagi Harada syndrome;Trab,trabeculectomy.

Visual acuity remained stable in 33.3% eyes, improved in 30% eyes and deteriorated in 36.7% eyes.

# International Journal of Advances in Engineering and Management (IJAEM) Volume 4, Issue 7 July 2022, pp: 254-263 www.ijaem.net ISSN: 2395-5252

Table 7: Status of Visual Acuity following after Surgeries

Visual Acuity Status	Frequency	Percent
Deteriorated	11	36.7
Improved	9	30.0
Stable	10	33.3
Total	30	100.0

The preoperative mean IOP was 31.67  $(\pm 9.8)$ mmHg which was decreased to 12.7  $(\pm 4.0)$ mmHg at 3 months follow up.The preoperative LogMAR visual acuity was 1.42

 $(\pm 0.72)$  and at 3 months follow up it became 1.37  $(\pm 0.75)$ . Number of preoperative antiglaucoma medication was decreased from 3.17  $(\pm 0.59)$  to 0.17  $(\pm 0.53)$  at 3 months postoperatively.

Table8: Preoperative and 3 Months follow up

Parameters	-	3 Months follow up (n=30)	P value
ЮР	31.67 (±9.8)	12.7 (±4.0)	< 0.001
LogMAR Visual Acuity	1.42 (±0.72)	1.37 (±0.75)	<0.627
AGM	3.17 (±0.59)	0.17 (±0.53)	< 0.001

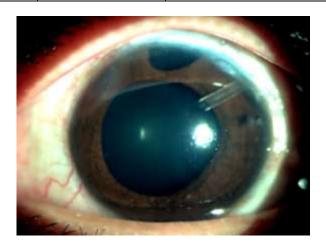



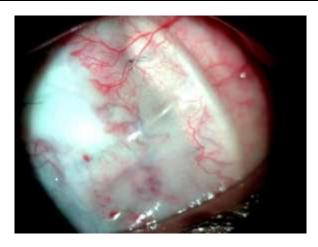

Figure: AADI tube in anterior chamber and plate in supero temporal region.

Complications included hyphaema(3.3%), choroidal detachment (3.3%) and choroidal and retinal detachment(6.6%).

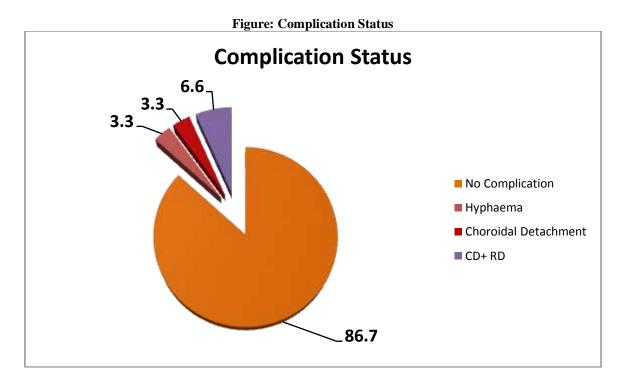

### IV. DISCUSSION:

Glaucoma drainage devices have been used widely in the treatment of refractive glaucoma and even as a primary glaucoma procedure. 19

The Aurolab Aqueous Drainage Implant is a new low-cost GDD which has been recently introduced; its design is inspired by the non-valvedBaerveldt Glaucoma Implant (BGI) 350~mm 2.

AADI is a valve-less drainage device without any flow restrictor, 20,21 requiring intraoperative tube ligation to prevent postoperative hypotony. This results in persistence of high IOP in postoperative period until the ligation-suture dissolves or is removed. Once patent, the nonvalved implants achieve good IOP reduction owing to its large filtration surface area, 22 buthypotony and its resultant complications are much more common if flow is not restricted by



using a suture ligature<sup>23-25</sup> This suture usually dissolves in 5–6 weeks postoperatively.

This prospective longitudinal study conducted at a tertiary eye hospital in Bangladesh evaluated 30 patients of refractory glaucoma treated with AurolabAquous Drainage Implant. The surgeries were done by single surgeonusing the same technique each time in the glaucoma department.

In our study The mean age was 24.97  $(\pm 16.5)$  years, the majority of patients were female at 56.7%, with male were 13(43.3%) .The preoperative mean IOP was 31.67 (±9.8)mmHg which was decreased to 12.7 (±4.0)mmHg at 3 months follow up., Number of preoperative antiglaucoma medication was decreased from 3.17  $(\pm 0.59)$  to 0.17  $(\pm 0.53)$  at final follow up.Our study result is differing from other study, George V. Puthuran, Paul Palmberg found the mean preoperative IOP was 34.7±9.9 mmHg with 3.2±0.7 AGMs. At 1 year, the mean IOP decreased to 15.10±6.7 mmHg with 1.51±1.1 medications<sup>26</sup>. Another study of Sushmita Kaushik, Pankaj Kataria, IOP reduced from preoperative mean 27.4±7.5mm Hg on maximum medication (including systemic acetazolamide) 14.6±10.74mm Hg, 13.8±7.5mm Hg, 12.8±5.6mm Hg and 14.7±5.8mm Hg at 1 week, 6 months, 1 year and 2 years postoperatively, respectively <sup>12</sup>.

None of the patients required oral acetazolamide for control of IOP at the last followup. The preoperative LogMAR visual acuity was  $1.42 (\pm 0.72)$  and at 3 months follow up it became 1.37 (±0.75). Visual acuity remains stable in 10 (33.3%) eyes, improved in 9 (30%) eyes and deteriorated in 11 (36.7%) eyes. The most common cause for vision loss was glaucoma followed by corneal oedema or cataract.Our study differ from study Vanita PathakRay,Divya P RaomedianLogMAR BCVA did not change preand postoperatively at last follow-up; notably, none developed loss of perception of Approximately 70% of eyes had stable or VA.<sup>28</sup> improvement of Α study SirishaSenthilshowedIn the AADI group, VA was same in 19 eyes (52.8%), improved in 11 eyes (30.6%), and decreased in 6 eyes  $(16.7\%)^{27}$ .

Complete success was 90% and qualified success was 96.6%. Our study result is differing from other study, Vanita Pathak Ray and Divya P Rao they found overall success was 87.5% <sup>28</sup>. Another study of Sushmita Kaushik, Pankaj Kataria reported the cumulative probability of success was 91.18% at 6 months and 81.7% at 18–24 months. <sup>12</sup>

Complications occurred in 4 patients after AADI implant. Choroidal detachment(3.3%) due to hypotony occurred in early postoperative period, Hyphaema occurred in 1(3.3%) patient and choroidal with retinal detachment occurred in 2 (6.6%).In our studyno eyes developed other serious sight threatening complications likeendophthalmitis or aqueous misdirection. A study of George V.Puthuran, Paul Palmberg reported forty-seven complications were seen in 38 eyes (24%) during the study period .During the early postoperative period (1 year)choroidal detachment was the most common complication followed by fibrinous reaction in anterior chamber and hypotony, Tube occlusion was seen in 2 eyes ,1 eye had retinal detachment.Delayed complications occurred in the form of corneal decompensation, graft failure, and delayed hypotony. Significant vision loss occurred in 9 eyes (5.7%) as the result of corneal decompensation (n = 3), retinal detachment (n = 1), aqueous misdirection (n =1), and hypotony maculopathy (n = 4).<sup>26</sup>

The shortcomings of this study include its small sample size and shorter follow-up period. Prospective, randomized trials with longer follow-up periods is needed to validate this technique. Despite these limitations, the surgical outcomes of this study show that valvelessAurolab Aqueous Drainage Implant is effective in lowering IOP from base line IOP.

### V. CONCLUSIONS:

We conclude that non valved low cost glaucoma drainage device is effective for controlling intraocular pressure and has the ability to be a viable low cost solutions for patients with refractory glaucoma. Still further follow-up is recommended to determine failure rate.

## **REFERENCES:**

- [1]. Vanita Pathak Ray FRCS (Ed), FRCOphth 2Divya P Rao, MS.Surgical outcomes of a new low-cost non-valved Glaucoma Drainage Device in refractory glaucoma: results at one year.
- [2]. Ramulu PY, Corcoran KJ, Corcoran SL, Robin AL. Utilization of various glaucoma surgeries and procedures in Medicare beneficiaries from 1995 to 2004. Ophthalmology. 2007;114: 2265e2270.
- [3]. Chakravarti T. The association of socioeconomic status with severity of glaucoma and the impacts of both factors on the costs of glaucoma medications: a cross-sectional study in West Bengal, India. J OculPharmacolTher. 2018;34:442e451.



- [4]. Shweta G Rathi, Natasha G Seth, Savleen Kaur, Faisal Thattaruthody, Sushmita Kaushik, Srishti Raj, Surinder S Pandav, Jagat Ram A prospective randomized controlled study of Aurolab aqueous drainage implant versus Ahmed glaucoma valve in refractory glaucoma: A pilot studyWebsite: www.ijo.in DOI: 10.4103/ijo.IJO 427 18
- [5]. Christakis PG, Zhang D, Budenz DL, et al. Five-year pooled data analysis of theAhmedBaerveldt comparison study and the Ahmed versusBaerveldt study. Am J Ophthalmol. 2017;176:118e126.
- [6]. Christakis PG, Kalenak JW, Tsai JC, et al. The Ahmed Versus Baerveldt study: five-year treatment outcomes. Ophthalmology. 2016;123:2093e2102.
- [7]. Budenz DL, Barton K, Gedde SJ, et al. Fiveyear treatment outcomes in the Ahmed Baerveldt comparison study. Ophthalmology. 2015;122:308e316.
- [8]. Pathak Ray V, Rao DP. Surgical outcomes of a new affordable non-valved glaucoma drainage device and Ahmed glaucoma valve: comparison in the first year. Br J Ophthalmol. 2018 June 26. pii: bjophthalmol-2017-311716 https://doi.org/10. 1136/bjophthalmol-2017-311716 [Epub ahead of print].
- [9]. Pathak Ray V, Rao DP. Surgical outcomes of a new low-cost nonvalved glaucoma drainage device in refractory glaucoma: results at 1 year. J Glaucoma. 2018;27:433e439.
- [10]. Rathi SG, Seth NG, Kaur S, et al. A prospective randomized controlled study of Aurolab aqueous drainage implant versus Ahmed glaucoma valve in refractory glaucoma: a pilot study. Indian J Ophthalmol. 2018;66:1580e1585.
- [11]. Rao DP, Pathak-Ray V. Combined cataract extraction with a new nonvalved glaucoma drainage device in adult eyes with cataract and refractory glaucoma. Indian J Ophthalmol. 2018;66:1278e1283.
- [12]. Sushmita Kaushik, Pankaj Kataria, Srishti Raj, Surinder Singh Pandav, Jagat Ram. Safety and efficacy of a low-cost glaucoma drainage device for refractory childhood glaucoma .Kaushik S, et al. Br J Ophthalmol 2017;101:1623–1627. doi:10.1136/bjophthalmol-2017-310276
- [13]. Kaushik S, Kataria P, Raj S, Pandav SS, Ram J. Safety and efficacy of low cost

- glaucoma drainage devices for refractory childhood glaucoma. Br J Ophthalmol 2017;101:1623-27.
- [14]. Ray VP, Rao DP. Surgical Outcomes of a New Low-Cost Nonvalved Glaucoma Drainage Device in Refractory Glaucoma: Results at 1 Year. J Glaucoma 2018;27:433-9.
- [15]. Christakis PG, Kalenak JW, Tsai JC, Zurakowski D, Kammer JA, Harasymowycz PJ, et al. The Ahmed VersusBaerveldt Study: Five-Year Treatment Outcomes. Ophthalmology. 2016;123(10):2093-102
- [16]. Schwartz AL and Anderson DR. Trabecular surgery. Arch Ophthalmol1974; 92(2): 134–138.
- [17]. Molteno AC: New implant for drainagein glaucoma: clinical trial. Br J Ophthalmol1969; 53: 606–615
- [18]. Pathak Ray V, Rao DP. Surgical outcomes of a new low-cost non-valved glaucoma drainage device in refractory glaucoma: results at one year. J Glaucoma. 2018;27:433–439.
- [19]. Reji Philip, PremanandChandran, NabeedAboobacker, MrunaliDhavalikar, Ganesh V Raman Intermediate-term outcome of Aurolab aqueous drainage implant Website: www.ijo.in DOI: 10.4103/ijo.IJO 675 18
- [20]. Lloyd MA, Baerveldt G, Fellenbaum PS, Sidoti PA, Minckler DS, Martone JF, et al. Intermediate-term results of a randomized clinical trial of the 350- versus the 500-mm2 Baerveldt implant. Ophthalmology 1994;101:1456-63.
- [21]. Krishna R, Godfrey DG, Budenz DL, Escalona-Camaaño E, Gedde SJ, Greenfield DS, et al. Intermediate-term outcomes of 350-mm(2) Baerveldt glaucoma implants. Ophthalmology 2001;108:621-6.
- [22]. Roy S, Ravinet E, Mermoud A. Baerveldt implant in refractory glaucoma: Long-term results and factors influencing outcome. IntOphthalmol 2001;24:93-100
- [23]. Budenz DL, Barton K, Feuer WJ, Schiffman J, Costa VP, Godfrey DG, et al. Ahmed Baerveldt Comparison Study Group. Treatment outcomes in the Ahmed Baerveldt Comparison Study after 1 year of follow-up. Ophthalmology 2011;118:443-52.
- [24]. Christakis PG, Tsai JC, Zurakowski D, Kalenak JW, Cantor LB, Ahmed II. The Ahmed versus Baerveldt study: Design, baseline patient characteristics, and



# International Journal of Advances in Engineering and Management (IJAEM)

Volume 4, Issue 7 July 2022, pp: 254-263 www.ijaem.net ISSN: 2395-5252

- intraoperative complications. Ophthalmology 2011;118:2172-9.
- [25]. Seah SK, Gazzard G, Aung T. Intermediate-term outcome of Baerveldt glaucoma implants in Asian eyes. Ophthalmology 2003;110:888-94
- [26]. George V. Puthuran, MS, Paul Palmberg, MD, HiruniKaushalyaWijesinghe, MS, Subbaiah R. Krishnadas, DNB, Alan Robin, MD.Intermediate-Term Outcomes of an Affordable Aqueous Drainage Implant in Adults with Refractory Glaucoma. Ophthalmology Glaucoma 2019;2:258-266 a 2019 by the American Academy of Ophthalmology.
- [27]. SirishaSenthil, FRCS,1 MS, SriRamaniGollakota, DNB,1 Mohammad Hasnat Ali, MBA,2 KiranmayeTuraga, MS,3 SwathiBadakere, MS,1Rashmi Krishnamurthy, DNB,1 Chandra Garudadri, MD, FRCS. Comparison of the Low-Cost Nonvalved Glaucoma Drainage Device with Ahmed Glaucoma Valve in Refractory Pediatric Glaucoma in Indian Eyes. Ophthalmology Glaucoma 2018;1:167- 174 a 2018 by the American Academy of Ophthalmology.
- [28]. Vanita Pathak Ray, FRCS (Ed), FRCOphth\* and Divya P. Rao, MS†.Two-Year Outcomes of the New Low-cost NonvalvedAurolab Aqueous Drainage Implant in Refractory Glaucoma(J Glaucoma 2020;29:767–772).